

Vol 06 issue 10 Section: Healthcare Category: Research Received on: 13/03/14 Revised on: 15/04/14 Accepted on: 10/05/14

THE EFFECTS OF AQUEOUS EXTRACT HIBISCUS SABDARIFFA ON SPERMATOGENESIS AND SPERM PARAMETERS OF MICE

Omer H. Arabi¹, Mutman A. Kahil², Nasir A. Ibrahim³

¹Department of Animal Health Faculty of Animal production, University of Gezira, Sudan

²Center of Biosciences and Biotechnology, Faculty of Engineering and Technology, University of Gezira, Sudan

³Department of Biochemistry and Biotechnology, Faculty of Veterinary Medicine, Uniersity of ALbutana, Sudan

E-mail of Corresponding Author: nasir.adam@yahoo.com

ABSTRACT

This study was aim to evaluate the effect of aqueous fruit extract of *Hibiscus sabdariffa Linn* on spermatogenesis and sperm of mice. Adult male mice (n=30) included in the present study. The mice were eight weeks old and their average weight was 28±3g. Male mice housed in temperature controlled rooms (25°C) with constant humidity (40-70%) and 12h/12h light/ dark cycle according experimental protocols. Thereafter, the mice were randomly divided into control (n=10) and experimental group (n=20). The control group received daily 8 ml distilled water, group-1 of the experimental group received 50 gm/Kg/BW and group-2 received 100 gm/Kg/BW of aqueous extract of *Hibiscus sabdariffa*. The experiment extended for 21 days. The results of this study showed that there was an increase in the average body weight in the experimental groups compared with the control group with a significant difference (p<0.05). While the testis weight, sperm counts, sperm motility and viability decreased in the experimental groups compared with the control group with a significant difference (p<0.05). The effect of *Hibiscus sabdariffa* on Sex hormones the study showed that there was significant different (p> 0.05) in FSH; LH and testosterone hormones when compared with control In study of testis histology showed a significant decrease in the lumina spermatozoa. The study concluded that *Hibiscus sabdariffa* has adverse effect on spermatogenesis and sperm parameters of mice.

Keywords: Aqueous, *Hibiscus sabdariffa*, spermatogenesis, sperm parameters, mice

INTRODUCTION

The roselle (Hibiscus sabdariffa) is a species of Hibiscus native to the Old World tropics, used for production of bast fiber and as an infusion (Chau, J. W et. al. 2000). The calyces, which are rich in compounds contain phenolic gossypetin, glucoside, hibiscin, hibiscus anthocyanin and hibiscus protocatechuic acid, diuretic choleretic effects, decreasing viscosity of the blood, reducing blood pressure and stimulating intestinal peristalsis (Ali and Salih, 1991; Owulade

et al., 2004). Tseng et al., (1996) found that the mechanism of this protective effect associated with the scavenging of free radicals Hibiscus protocatechuic acid also inhibits lipopolysaccharide induced rat hepatic damage. Although the mechanism of action of H. Sabdariffa as a cholesterol-lowering agent was not elucidated in this work, it hypothesized, albeit with no experimental evidence, that the extract may contain some compounds that activate hormonal secretions, such as adrenocortical

hormones, which stimulate the metabolic pathway by conversion of cholesterol into other compounds. The anti cholesterol action of Hibiscus sabdariffa (0.5% or1%) confirmed in rabbits fed cholesterol for 10weeks. This treatment was effective in reducing the serum concentrations of triglycerides, total cholesterol and low-density lipoprotein cholesterol, and in mitigating atherosclerosis in the aorta (Chen et al., 2003). Kanokwan Sukjail and Ampa Luangpirom (2010) studied aqueous seed extract of Hibiscus sabdariffa in male rats, and found that all treated groups showed decreasing of sperm concentration, percentage of normal motile sperms and vital sperms, while the percentage of abnormal sperms increased. The lactogenic effect of ethanol seed extract of Hibiscus sabdariffa was also found in both sexes of albino rats, and median lethal dose (LD.50) of this extract was above 5000 mg/kg BW of rats (Gaya I, et al. 2008). In Nigeria, Hibiscus sabdariffa Linn. Seed tea was use traditionally to enhance lactation in case of poor milk production in human (Gaya I, et al. 2008).

MATERIALS AND METHODS

Experimental animals

Adult mice (n=30) included in the present study. The mice were 8 weeks old with average weight 28±3g each. Male mice housed in temperature controlled rooms (25°C) with constant humidity (40-70%) and 12h/12h light/ dark cycle according experimental protocols. All animals treated in accordance to the Principles of Laboratory Animal Care. All mice fed a standard diet. The daily intake of animal water monitored at least one week before start of treatments to determined the amount of water needed per experimental animal. Thereafter, the mice were randomly divided into control (n=10) and experimental groups (n=20). The control group received daily 8 ml distilled water. However, the experimental groups split into two groups each included ten mice. Group-1, received 50 gm/Kg/BW and group-2, received 100

gm/Kg/BW of *Hibiscus sabdariffa* for 21 consequence days.

Epididymis sperm count, viability and motility

Sperms from the cauda epididymis released by cutting into 2 ml of medium containing 0.5% bovine serum albumin .After 5 min incubation at 37°C (with 5% CO2), the cauda epididymis sperm reserves determined using the standard hemocytometric method and sperm motility analyzed with microscope (Olympus IX70) at 10 field and reported as mean of motile sperm according to WHO method.

Hormones measured

Serum collected at termination used for assaying for total testosterone, FSH and LH. Testosterone, FSH and LH measured using a commercial ELISA kit. Which is based on competive binding of hormones on immbilised antibody. Horse radish peroxidase was use for color development and absorbance at 420nm measured on a plate reader. Value are reported as ng/ml of serum.

Histology and Light microscopy

The testes fixed in 10% formalin and embedded in paraffin. Five-micron thick sections prepared and stained with Hematoxylin and Eosin (H&E). The specimens examined under Olympus/3H light microscope-Japan.

Statistical analysis

Statistical comparisons were made using the ANOVA test for comparison of data in the control group and the experimental groups. The results expressed as mean \pm S.E.M (standard error of means). Significant difference is written in parentheses.

RESULT

Spermatogenesis and Sperm Parameters:

Effects of *Hibiscus sabdariffa* on Spermatogenesis and Sperm Parameters summarized in table.1.&2 the obtained data shows that there were statistically high significant (p<0.05) decrease in body, testis weight, sperm counts, sperm motility and viability in all experimental groups, including

50gm/Kg/BW and 100gm/Kg/BW the roselle - treated compared with the control group. In sex hormones the study showed that there was significant different (p< 0.05) in FSH, LH and testosterone hormones when compared with control.

Histology investigations

Histological observations regular seminiferous tubule with normal germinal epithelium morphology in control sections (Figure.1.). Treated mice showed regular seminiferous tubule with normal germinal epithelium morphology. Sperm presence in lumen and was significantly decrease in the lumina spermatozoa at 50 mg/kg/BW and 100 mg/kg/BW concentration of *Hibiscus sabdariffa* (Figure. 2. A and B).

DISCUSSION

Herbal medicine is based on the premise that plants contain natural substances that can promote health and reduce illness (Craig, 1999). Titilayo O.et al, (2008) who report that the rat received 2000 mg/kg dose of 50% ethanol extracts experienced consistent loss of weight. There were statistically high significant decrease in body, testis weight, sperm counts, sperm motility and viability in present study. This result was consistence by Kanokwan Sukjail and Ampa Luangpirom (2010) who studied the effect of aqueous seed extract of Hibiscus sabdariffa Linn, in male rates and found that impairment of spermatogenesis bv decreasing of sperm concentration, percentage of normal motile sperms and vital sperms, while the percentage of abnormal sperms increased. Also, finding by Yomna, I (2010) whom were found that the effect of different doses of H. sabdariffa Linn. either cold or boiled, alter normal sperm morphology and testicular ultrastructure and adversely influence the male reproductive fertility in albino mice. In the present study sex hormones FSH, LH and testosterone was significant different. This result was not consistenc with result obtained by Omotuyi, et al (2010) whom reported that Serum

levels of follicle stimulating hormone (FSH) in male rabbits administered 200 mg/kg body weight oral doses of anthocyanin preparations with time. In water control group, FSH rose steadily from day 0 to day 7, remained fairly constant till day 21 and decreased rapidly to the lowest on day 28. Groups administered with anthocyanin-extract showed gradual rise from day zero to day 28. Serum FSH of anthocyanin control increased gradually from day 0 to day 21 and decreased slightly on day 28 and Serum levels of testosterone in male rabbits administered 200 mg/kg body weight oral doses of anthocyanin preparations with time. The water-control group showed fairly constant testosterone levels throughout the experimental period. For anthocyanin control group, testosterone levels decreased from day 0 to day 21 and increased to the peak on day 28. Anthocyanin extract showed decreased serum testosterone from day 0 to day 7 and increased steadily to the peak value on day 28. This trend is similar to that of group administered wholeextract. In histological investigation the lumen of seminiferous tubules showed a significant decrease in the lumina spermatozoa. This result was not similar with the result obtained by Orish E, et al (2004) who found that in the study testicular effects of sub-chronic effect of Hibiscus sabdariffa (HS) calyx aqueous extract on the rat testes. 1.15 g/kg dose group showed distortion of tubules and a disruption of normal epithelial organization, while the 2.3 g/kg dose showed hyperplasia of testis with thickening of the basement membrane. The 4.6 g/kg dose group, on the other hand, showed disintegration of sperm cells. The effects observed with most of the plant and plant-based products have been attributed to the antispermatogenic and/or antisteroidogenic properties of one or more active ingredients. (Shereen C, et al, 2010)

CONCLUSION

The results of this study showed that there is an increase in the average body weight in the

experimental groups with a significant difference (p<0.05). While the testis weight, sperm counts, sperm motility and viability decreased in the experimental groups with a significant difference (p<0.05). Sex hormones FSH, LH and testosterone was significant different (p<0.05) In histological study showed that the lumen of the seminiferous tubules was a significant decrease in the luminal spermatozoa. The study concluded that *Hibiscus sabdariffa* has adverse effect on spermatogenesis and sperm parameters of mice.

ACKNOWLEDGEMENT

This work was kindly sponsored by University of Gezira. The authors would like to express their gratitude to the Center of Biotechnology and Bioscience, Faculty of Engineering and Technology, University of Gezira.

REFERENCES

- 1. Ali, M. B. and Salih, W. M. (1991). Investigations of the antispasmodic potential of Hibiscus sabdariffa calyces. *Journal of Ethnopharmacol* 31: 249–257.
- Chau, J. W.; Jin, M. W.; Wea, L. L.; Chia, Y. C.; Fen, P. C.; Tsui, H. T. (2000). "Protective effect of Hibiscus anthocyanins against tert-butyl hydroperoxide-induced hepatic toxicity in rats". Food and Chemical Toxicology 38 (5): 411–416.
- 3. Chen, C-C., Hsu, J-D., Wang, S-F. (2003). Hibiscus sabdariffa extract inhibits the development of atherosclerosis in cholesterol-fed rabbits. Journal of Agric Food Chem. 51: 5472–5477.
- 4. Craig, W.J. (1999). Health-promoting properties of common herbs. *Am J ClinNutr.70(suppl): 491S-499S*.
- Kanokwan Sukjail and Ampa Luangpirom (2010). Effect of aqueous hibiscus sabdariffa linn. seed extracton plasma prolactin and seminal quality in male mice. " 4'h Sino-Thai International conference.

- Gaya I, Mohammad, O.M.A', Suleiman, A.M., Maje, M.l. and Adekunle, A.B. (2008). Toxicological and lactogenicstudies on the seed of Hibiscus sabdariffa Linn. (Ma\vaceae) extract on serum Prolactin Levels Of Albino Wistar Rats. *Journal of Endocrinology* 5(2). 1540-2606.
- 7. Omotuyi1, I,O., Ologundudu1, A. Onwubiko V. O., Wogu M. D. and Obi F. O.(2010)
- 8. Hibiscus sabdariffa Linn anthocyanins alter circulating reproductive hormones in rabbits (Oryctolagus cuniculus). *Journal of Diabetes and Endocrinology Vol.* 1(3), pp. 36-45,.
- 9. Orish E, Danladi C and Onyenmechi J.(2004). Testicular effects of sub-chronic administration of *Hibiscus sabdariffa* calyx aqueous extract in rats. *J Reproductive Toxicology*, 18, 2: 295–298
- Owulade MO, Eghianruwa KI, Daramola FO. (2004). Effects of aqueous extracts of Hibiscus sabdariffa calyces and Ocimum gratisimum leaves in intestinal transits in rats. *Journal of Biomed Res.* 7: 31–33.
- Tseng, T.H., Hsu, J.D., Lo, M.H., Chu, C.Y., Chou, F.P and Huang, C.J. (1998). Inhibitory effect of Hibiscus protocatechuic acid on tumour promotion in mouse skin. Cancer Letter. 126 (2): 199-207
- 12. Shereen C, Selvaraju V, Rajamanickam J. and Premendu P.(2010). Effects of plants and plant products on the testis. *Asian Journal of Andrology* 12: 468–479.
- 13. Titilayo O. Fakeye , Anirban Pal, D. U. Bawankule, N. P. Yadav and S. P. S. Khanuja (2008). Toxic Effects of Oral Administration of Extracts of Dried Calyx of Hibiscus sabdariffa Linn. (Malvaceae). Phytotherapy Res. DOI: 10.1002.
- 14. Yomna ,I (2010). Effect of extract of Hibiscus on the ultrastructure of the testis in adult mice. *Acta Histochemica* 114,(4), 342–348

Table.1. The effects of Aqueous extract Hibiscus sabdariffa on sperm parameters of mice

Parameter	Control(n=10)	G. 1 Hibiscus sabdariffa (50mg/kg-/day) (n=10)	G.2Hibiscus sabdariffa (100mg/kg/day) (n=10)
Body (gr)	28.20±0.67	31.00±0.56*	31.8±0.39*
Testis (gr)	0.20 ± 0.081	0. 14±0.056*	0.16±0.064*
Sperm concentration (tota count) (No of sperm/rat 10 ⁶)	1 65.30±3.06	32.9±0.99*	19.87±1.78*
Motility (%)	35.79 ± 2.36	27.1±0. 35*	8.60±0.62*
Viability(%)	65.26±3.06	28.87±073*	11.19±1.16*

Significant* (P<0.05)

Table.2. The effects of Aqueous extract of Hibiscus sabdariffa on Sex hormones

Parameter	Control(n=10)	Experiment Group
FSH (ng/ml)	0.11±0.07	0.19±0.01*
LH(ng/ml)	0.14±0.02	0.15±0.0 3*
Testosterone (ng/ml)	0.33±0.09	0.17±0.02*

Significant * (P<0.05)

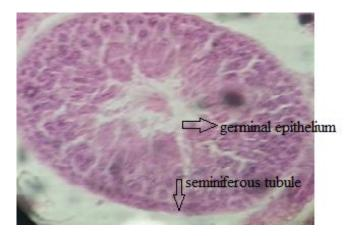

Figure 1: Regular seminiferous tubule with normal germinal epithelium morphology, in control group. (X400).

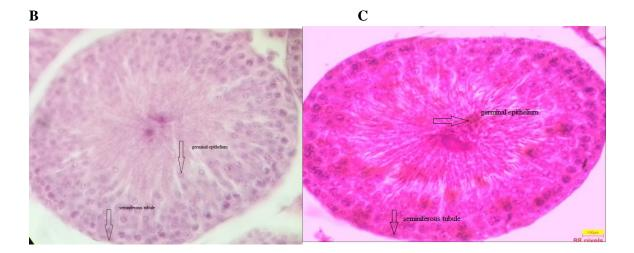

Figure 2. B & C. Regular seminiferous tubule with normal germinal epithelium morphology and sperm presence in lumen and a significant decrease in the luminal spermatozoa in 50gm/Kg/BW and 100gm/Kg/BW roselle. (X400).