

Vol 05 issue 20 Section: Healthcare Category: Case Report Received on: 03/09/13 Revised on: 24/09/13 Accepted on: 16/10/13

TRICHOSPORON ASAHII, AN EMERGING NOSOCOMIAL PATHOGEN: ARE WE AWARE?

Sanjay Kumar Mallick¹, Silpi Basak², Monali N. Rajurkar³

¹Department of Microbiology, North Bengal Medical College, Sushrutanagar, Darjeeling (W.B), India

²Department of Microbiology, Jawaharlal Nehru Medical College, Wardha (M.S.), India ³Department of Microbiology, C.M.Medical College, Nehru Nagar Road, Bhilai, C.G., India

E-mail of Corresponding Author: sanjay_slg@hotmail.com

ABSTRACT

Background and Objective: *Trichosporon asahii* are basidiomycetous yeast-like anamorphic organisms and presently that are widely distributed in nature and found predominantly in tropical and temperate areas. Now it has been considered as an emerging nosoocomial pathogen with increasing morbidity and mortality. Urinary tract infections due to *Trichosporon asahii*, are frequently associated with indwelling medical devices. Very few studies have reported *Trichosporon asahii* infections from India. Here, we present four cases of nosocomial urinary tract infections due to *Trichosporon asahii*, with an update on Trichosporon asahii.

Methods: All 4 patients were admitted to Intensive Care Unit (ICU) and were catheterized. The patient's urine samples were sent to Microbiology department for microscopical examination and culture. The urine samples were cultured on blood agar, Mac Conkey's agar and Sabbouraud's dextrose agar.

Results: The growth on culture was identified as T. asahii by conventional tests and VITEK ID – YST card test.

Conclusion: The diagnosis of *Trichosporon asahii* is likely to be missed particularly in developing countries, because of a general lack of awareness and lack of acquaintance with its salient diagnostic features. All budding yeast cells observed in urine is not due to Candida species and there lie the importance of culture and different diagnostic test for Trochosporonosis.

Keywords: Trichosporon asahii, Nosocomial urinary tract infection, Antifungal therapy, Emerging pathogen

INTRODUCTION

The genus Trichosporon has a long and controversial history. It was first designated in 1865 by Beigel, who observed this microorganism causing a benign hair infection. The word Trichosporon has been derived from the Greekword and represents a combination of Trichos (hair) and sporon (spores). Trichosporon is a genus of anamorphic basidiomycetous yeast widely distributed in nature and which can form part of normal flora of oral cavity, gastrointestinal tract and genital tract [1]. Recently, Silvestre et al. have found that 11% of their 1,004 healthy male volunteers were colonized by Trichosporon species on their normal perigenital skin (scrotal, perianal and inguinal site of the body) [2]. Trichosporon sp belongs to a medically important fungus that is associated with mucosa-associated and superficial infections in immunocompetent host [3,4]. These arthroconidial yeasts are well known as causative agents of white piedra (meaning "stone" in Spanish), and onychomycosis, but they are also reported to be opportunistic pathogens causing deep-seated and widely disseminated infections in immunocompromised patients [5,6]. Disseminated infection due to Trichosporon species is one of the emerging mycoses in neutropenic patients, particularly they are treated when for haematological malignancy with cytotoxic and immunosuppressive therapy [7, 8]. Diagnosis of trichosporonosis is difficult and is often not confirmed until autopsy.

The diagnosis of Trichosporonosis is likely to be missed, particularly in developing countries, because of a general lack of awareness and lack of acquaintance with the salient diagnostic features of the etiologic agent. In the past, only one species Trichosporon beigelli was considered as pathogenic for man. But with DNA studies and ultrastructural studies taxonomic classification includes several species of Trichosporon. Identification of species from the Trichosporon genus by conventional methods is often difficult and is frequently inconclusive. This situation is further complicated by the lack of in vitro standardized antifungal sensitivity tests. These obstacles have resulted in the limited availability of information on the epidemiology, diagnosis and therapeutics of trichosporonosis [4,5]. Barring a few sporadic case reports, there is no information on the prevalence of trichosporonosis in India Here, we report four cases of [9,10,11]. nosocomial urinary tract infections caused by Trichosporon asahii with an update.

CASE REPORT

Patient 1: An 81-year-old hypertensive woman with cerebral infarct leading to right sided hemiplegia was admitted to Medicine ICU. As per medical records she was a diabetic and hypertensive. not any on sort of immunosuppressive medication and was HIV seronegative. On admission the patient was catheterized immediately and put on intravenous ceftriaxone therapy and placed on mechanical

ventilation. Her hospital course was subsequently complicated by upper respiratory infection with *Acinetobacter baumannii*, which was treated with ceftazidime followed by imipenem.

Patient 2: A 52-year-old woman having accidental insecticide poisoning was admitted to Medicine ICU. After four days of stay in the intensive care unit, her general condition was deteriorated and she had pyrexia of 102° F. Her blood parameters were as follows: Haemoglobin (Hb) 6.8 g/dL, Total leucocyte count (TLC) 12,840/mL (neutrophil 78%, lymphocyte 14%, monocyte 8% and eosinophil 0%). Serum urea 48 mg/dL, serum creatinine 2.1mg/dL. Routine examination of urine, revealed pus cells in clumps and leucocyte esterase was positive. Her blood culture and urine culture was sent to Microbiology laboratory.

Patient 3: A 45-year-old man with a history of Noninsulin dependent diabetes mellitus (NIDDM) was admitted to Trauma ICU following an accident. The patient was also catheterized on admission. On physical examination his general condition was found satisfactory but he had pyrexia of 101°F. His blood parameters were as follows: Hb 12.8g/dL, TLC 8700/mL (Neutrophil 40%. Lymphocyte Monocyte 02%, 54%. Eosinophil 04%). Serum urea 36 mg/dL, serum creatinine 0.8 mg/dL, Plasma Glucose level fasting was 230 mg/dl and serum electrolytes (Na+ 137 mmol/L and Cl 92 mmol/L).

Patient 4: A 73-year-old man with a history of NIDDM, hypertension, and ischemic heart disease was admitted to Medicine ICU in a comatose state following cerebellar hemorrhage and placed on mechanical ventilation along with IV fluids infusion and catheterization. On physical examination he was found to be severely ill, dyspnoeic at rest, anaemic and had pyrexia of 102° F. His haemoglobin was 7.2 gm/dL, leucocyte count 9800/mL, platelets 41000/mL. The patient's

blood culture was sent and serological tests for Dengue were done which was negative.

As a routine, on 7th day of ICU stay all those three (no.1, 3 & 4) patients' urine sample was sent for routine microscopical examination and culture &sensitivity tests. The 2nd patient's urne sample was sent to Microbiology laboratory on 4th day of ICU stay for the same tests. Under microscopical examination all the 4 patients' urine sample showed plenty of pus cells and budding yeast like cells. Hence, urine samples were inoculated on blood agar, MacConkey's agar, Sabouraud's dextrose agar (SDA) with chloramphenicol and cycloheximide and Hi chrome Candida agar and the plates were incubated at 37^{0} C. Another SDA plate was incubated at 22^{0} C also.

After overnight incubation, on Blood agar, tiny creamy white colonies were observed and on MacConkey's agar there was no growth. On SDA plates (at 22°C & 37°C) tiny creamy white, wrinkled yeast like colonies were grown [Figure-1]. On 5th day deep furrow was observed in the colonies grown on SDA plates. On chrome agar dry wrinkled colonies which were light blue in colour was observed. Gram's staining of the colony grown on all the plates were done which revealed Gram positive budding yeast cells with septate hyphae and arthrospores [Figure 2]. The diagnosis of Trichosporon sp was established by demonstration of yeast forms in the microscopical examination of urine and budding yeast cells and arthroconidia in the cultures.

The species identification of *Trichosporon asahii* was based upon verification of its salient diagnostic morphological and physiological characteristics, employing the standard techniques [12]. Slide culture on 2% malt agar showed budding yeast like cells and true hyphae forming abundant rectangular arthroconidia. The isolates were also tested for (i) resistance to 0.1% cycloheximide, (ii) growth at 37°C, and 45°C on SDA. (iii) Diazonium blue B colour reaction (iv) urease activity on Christensen's urea medium, (v) carbohydrate and nitrogen assimilation profiles as

determined by the Vitek 2 (BioMerieux, France) yeast identification system [13].

The VITEK ID-YST card consists of 64 wells with 47 fluorescent biochemical tests. They comprise 20 carbohydrate assimilation tests: adonitol (ribitol), D-trehalose, D-cellobiose, dulcitol, Dgalactose, D-glucose, lactose, D-maltose, Dmannitol, D-melibiose, D-melezitose, palatinose, D-raffinose, L-rhamnose, sucrose, salicine, Lsorbose, D-sorbitol, D-L-lactate, and succinate. The six organic acid assimilation tests are Nacetyl-glucosamine, methyl- a-D-glucopyranoside, citrate, D-galacturonate, D-gluconate, and monomethylester- succinate. The eight substrates for the detection of the oxidases are coupled with 4methylumbelliferone (4MU).

The isolates were grown in presence of 0.1% cyloheximide, hydrolysed urea, Diazonium blue B reaction positive and grown at 37^{0} C but not at 45^{0} C (2). Slide culture on 50% glucose peptone agar showed thick walled structure resembling chlamydoconidia.

Trichosporon species differ from Candida species in several respects that they do not produce a germ tube, as does Candida albicans; they can form both hyaline septate hyphae as well as pseudohyphae; and they produce arthroconidia [14]. It is very important that Trichosporon and Geotrichum species both can produce arthroconidia. But Trichosporon sp. differ from Geotrichum sp. that Trichosporon sp. can hydrolyse urea but Geotrichum sp. cannot [15].

Two more consecutive urine samples of the patients were obtained and analyzed. Isolation of Trichosporon asahii in these two consecutive urine samples with a significant number of pus cells (15-20/HPF) and absence of any bacteria isolated established *Trichosporon asahii* as an etiological agent of UTI in these patients. All the 4 patients' blood culture was sterile. Out of these 4 patients, 3 patients recovered after antifungal treatment.

DISCUSSION

The source of superficial and deep-seated

Trichosporon infections is still the subject of considerable debate. The mode of transmission increase in profoundly immunocompromized patients. Trichosporon spp. is one of the emerging mycoses, and Urinary tract infections by Trichosporon asahii may also occur, especially in patients with urinary tract obstruction or those undergoing catheterization and on prolonged antibiotic therapy. These infections represent a challenge for clinicians, as there are no clear and specific indications for the clinical interpretation of Trichosporon spp. Recovery in urine, although unusual, renal damage and aggravation of renal dysfunction may occur [16]. To the best of our knowledge this is the first report from India implicating Trichosporon asahii as an agent of urinary tract infection in catheterized patient. Isolation of the same yeast in three consecutive urine samples and the fact that no bacteria was isolated, establishes Trichosporon asahii as an etiological agent of urinary tract infection in those patients. The fact that there was clearance of organisms from the urinary tract with recovery of three patients following antifungal treatment strongly associates the fungi as a cause of UTI. Factors that enhance mucosal colonization and subsequent invasion of Trichosporon spp. include morphological switching, the ability to adhere to abiotic surfaces by biofilm formation around the catheter, thermotolerance, the expression of cell wall components, enzyme production and broad spectrum antibiotic treatment, breaks in mucosal barriers etc. [17]. All the 4 patients exhibited risk factors such as low immune status, presence of indwelling catheter and prolonged use of broad spectrum antibiotics etc.

Trichosporon spp. are occasionally a part of normal flora of human skin. In fact this yeast has been documented on intact perigenital skin in 12.4% of the population in one study [18]. Therefore, it is possible that the organism colonized the catheter from the human flora during catheterization and subsequently progressed towards invasive trichosporonosis. Nosocomial urinary tract infection due to *Trichosporon asahii* has been reported from Chile also [19].

Trichosporonosis is usually an insidious disease but it can present as an acute opportunistic infection in susceptible persons. Clinicians, therefore, need to have an increased awareness of this organism and to note that trichosporonosis may appear similar to disseminated candidiasis both in its clinical and histopathologic appearance and in the type of patient infected. Treatment at this time appears to be less effective, and the mortality rate is high. Its diagnosis is likely to be missed particularly in developing countries, because of a general lack of awareness and lack of acquaintance with the salient diagnostic features of the etiological agent.

CONCLUSION

We hereby conclude, that as a Clinical Microbiologists we must be aware that Trichosporon asahii is an emerging pathogen to cause Nosocomial or Health Care Associated Infection (HAI) which is difficult to treat and can only be detected if specific tests are done to differentiate it from Candida species.

ACKNOWLEDGEMENTS

The authors are thankful to The Director of Anandalok Sonoscan center Pvt. Ltd. Siliguri, West Bengal, for allowing them to use Vitek2 compact system for this work.

REFERENCES

- Middelhoven, W.J.; Scorzetti, G.; Fell, J.W. (1999). Trichosporon guehoae sp nov., an anamorphic basidiomycetous yeast. Can J Microbiol. 45, 686-690.
- Silvestre A.M., Miranda M.A.R. and Camargo Z.P. (2010) Trichosporon species isolated from the perigenital region, urineand catheters of a Brazilian population. Braz. J. Microbiol. 41:628-634
- 3. Hoy, J.; Hsu, K.C.; Rolston, K.; Hopfer, R.L. ; Luna, M.; Bodey, G.P. (1986) Trichosporon

beigelii infection: a review. Rev. Infect. Dis. 8, 959-967.

- Gueho, E.; Smith, M.T.; de Hoog, G.S.; Billon-Grand, G.; Christen, R.; Batenburg-van der Vegte, W.H. (1992). Contributions to a revision of the genus Trichosporon. Antonie Van Leeuwenhoek. 61, 289-316.
- Chagas-Neto, T.C.; Chaves G.M.; Melo, A.S.A.; Colombo, A.L. (2009). Bloodstream infections due to Trichosporon spp.: Species distribution, Trichosporon asahii genotypes determined on the basis of ribosomal DNA intergenic spacer 1 sequencing, and antifungal susceptibility testing. J. Clin. Microbiol., 47, 1074-1081
- 6. Gross, J.W.; Kan, V.L. (2008). Trichosporon asahii infection in an advanced AIDS patient and literature review. AIDS. 22, 793-795.
- Walsh TJ, Newman KR, Moody M, Wharton RC, Wade JC. Trichosporonosis in patients with neoplastic disease. Medicine 1986;65:268-279
- Herbrecht R, Koenig H, Waller J, Liu KL, Gueho E. Trichosporon infections: clinical manifestations and treatment. J Mycol Med 1993;3:129-136
- Mussa AY, Singh VK, Randhawa HS, Khan ZU. Disseminated fatal trichosporonosis: First case due to Trichosporon inkin. J Mycol Med 1998;8:196-199
- Singh S, Singh N, Kochhar R, Mehta SK, Talwar P. Contamination of an endoscope due to Trichosporon beigelii. J Hosp Infect 1989;14:49-53
- Mathews MS, Prabhakar S. Chronic meningitis caused by Trichosporon beigelii in India. Mycoses 1995; 38:125-126.

- Gueho E, Smith MTh, deHoog GS. Trichosporon Behrend. In: The Yeasts, a taxonomic study, 4th ed. Kurtzman CP, Fell JW, Eds. (Elsevier Science BV, The Netherlands) 1999:854-872.
- Graf B, Adam T, Zill E, Gobel UB. Evaluation of the VITEK-2 system for rapid identification of yeasts and yeast like organisms. J Clin Microbiol 2000; 38:1782-1785.
- 14. Walsh T. Trichosporonosis. Infect Dis Clin North Am 1989; 3:43–51.
- De Hoogs G.S., GuarroJ.,geneJ.and Figueras M. J.2000.Atlasof clinical fungi, 2nd ed Guanabara, Rio de Janeiro,Brazil.
- Febre N, Silva V, Medeiros EA, et al. Microbiological characteristics of yeasts isolated from urinary tracts of intensive care unit patients undergoing urinary catherization. J. Clin. Microbiology. 1999; 37(5):1584-1586.
- Wolf DG, Falk R, Hacham M, Theelen B, Boekhout T, Scorzetti G, et al. Multidrug-Resistant Trichosporon asahii Infection of Nongranulocytic Patients in Three Intensive Care Units . J Clin Microbiol 2001; 39 :4420-5.
- Pini G, Faggi E, Donato R, Fanci R. Isolation of Trichosporon in a hematology ward. Mycoses 2005; 48:45-9.
- 19. Silva V, Zepeda G, Alvareda D. Nosocomial urinary tract infection due to Trichosporon asahii. First two cases in Chile. Rev Iberoam Micol 2003; 20: 21-3.

TOP SIDE

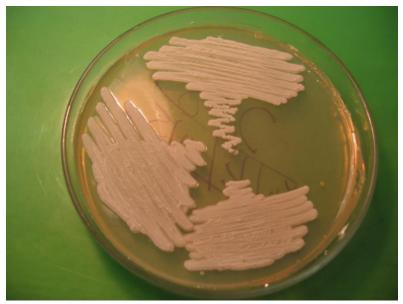

Figure 1: Colonies were seen on Sabouraud dextrose agar (SDA) Tiny, creamy- white, dry, wrinkled colonies were seen on Sabouraud dextrose Agar (SDA)

TOP SIDE

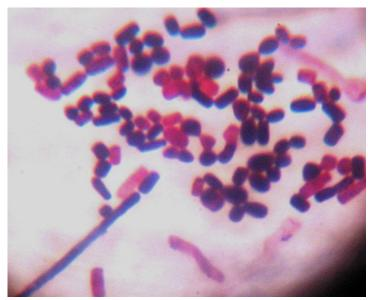

Figure 2: Gram stain of the colony (1000x) demonstrating septate hyaline hyphae with arthrospores and few budding yeast cells